T2 - Transversal



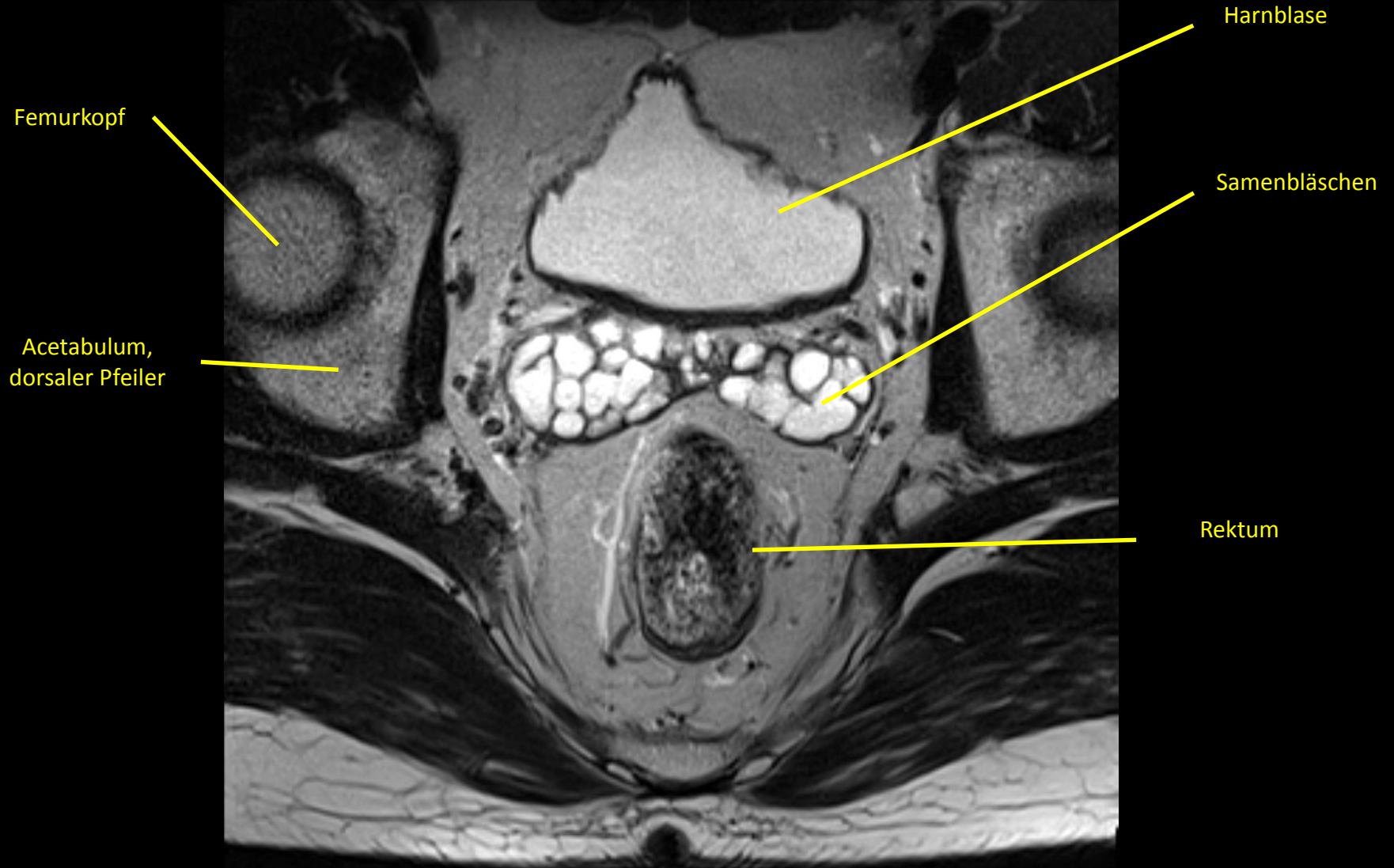

T2 - Transversal

Acetabulum,
anteriorer Pfeiler

Femurkopf



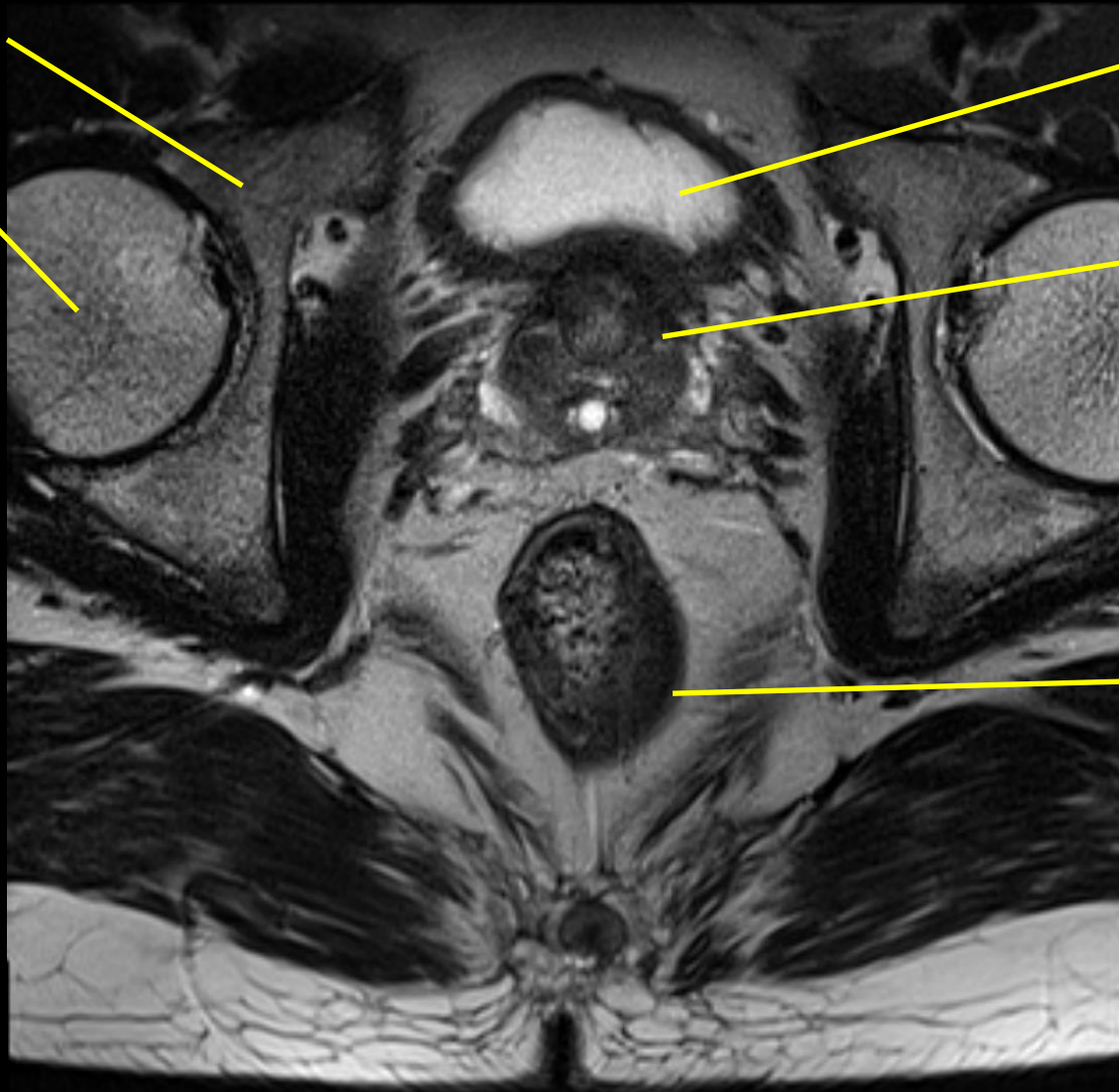

Harnblase

Prostatabasis

Rektum

T2 - Transversal

Prostata zentrale
Zone

Prostata periphere
Zone



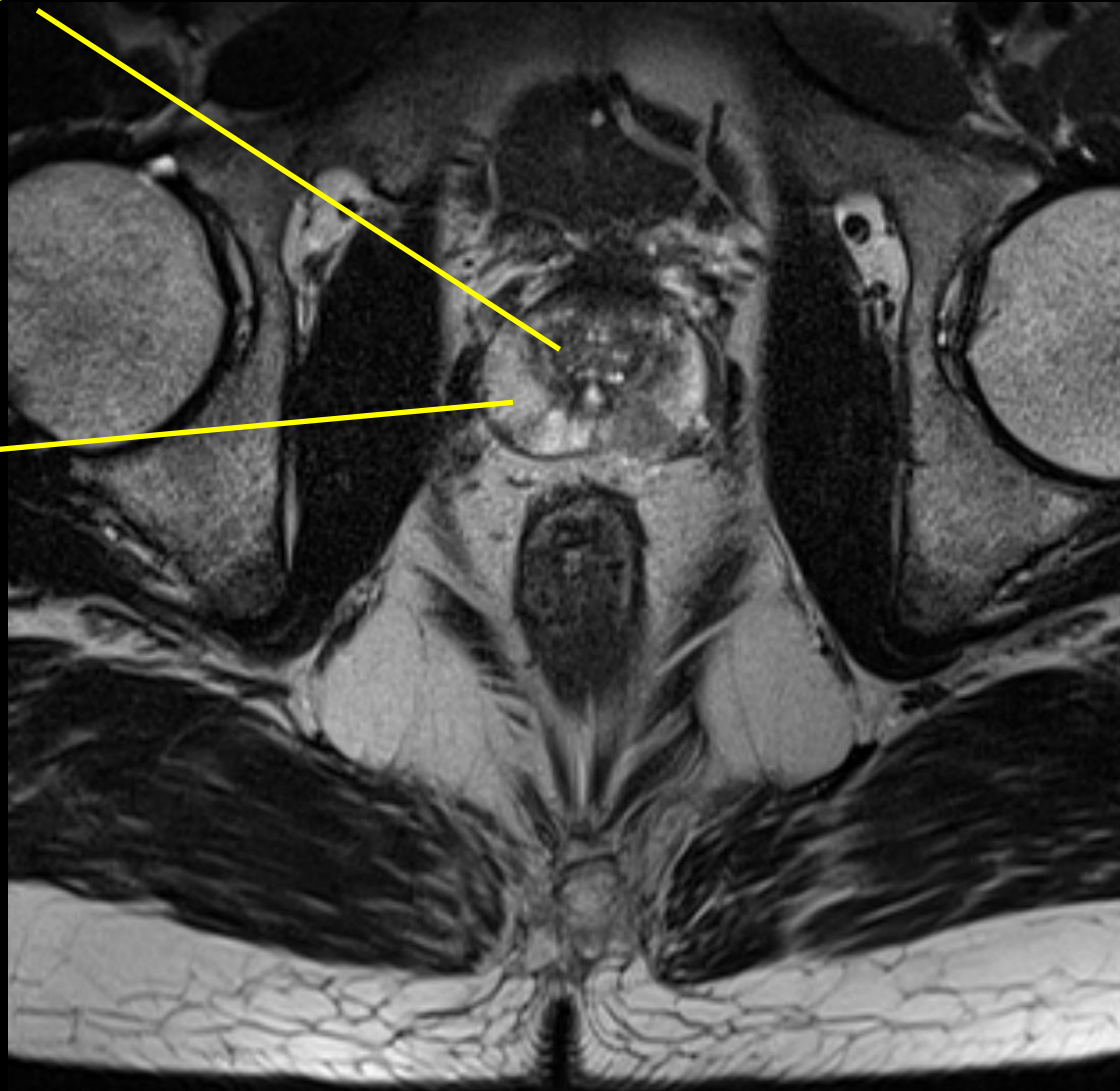

T2 - Transversal

Symphyse

Prostata Apex



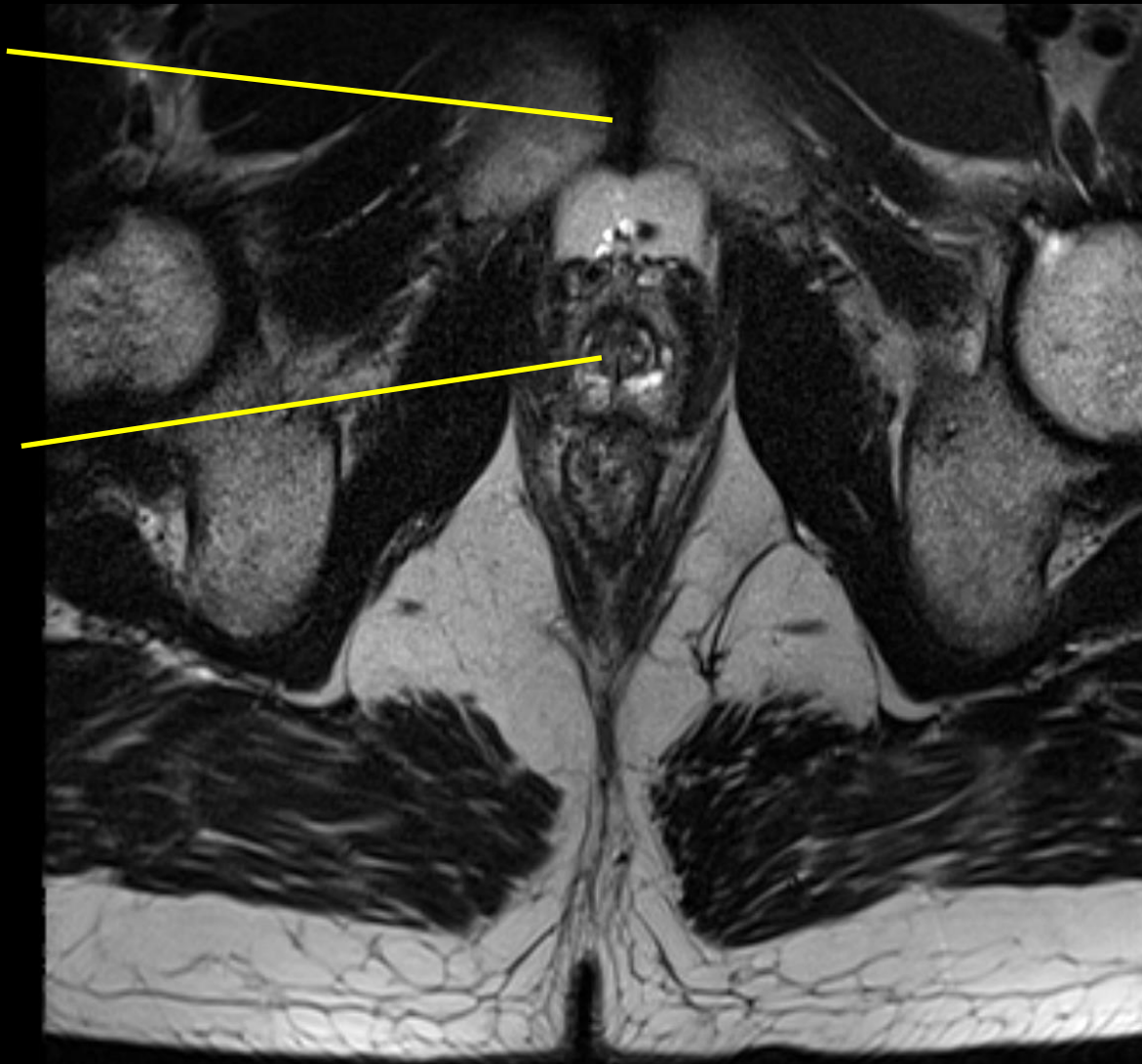

T2 - Transversal



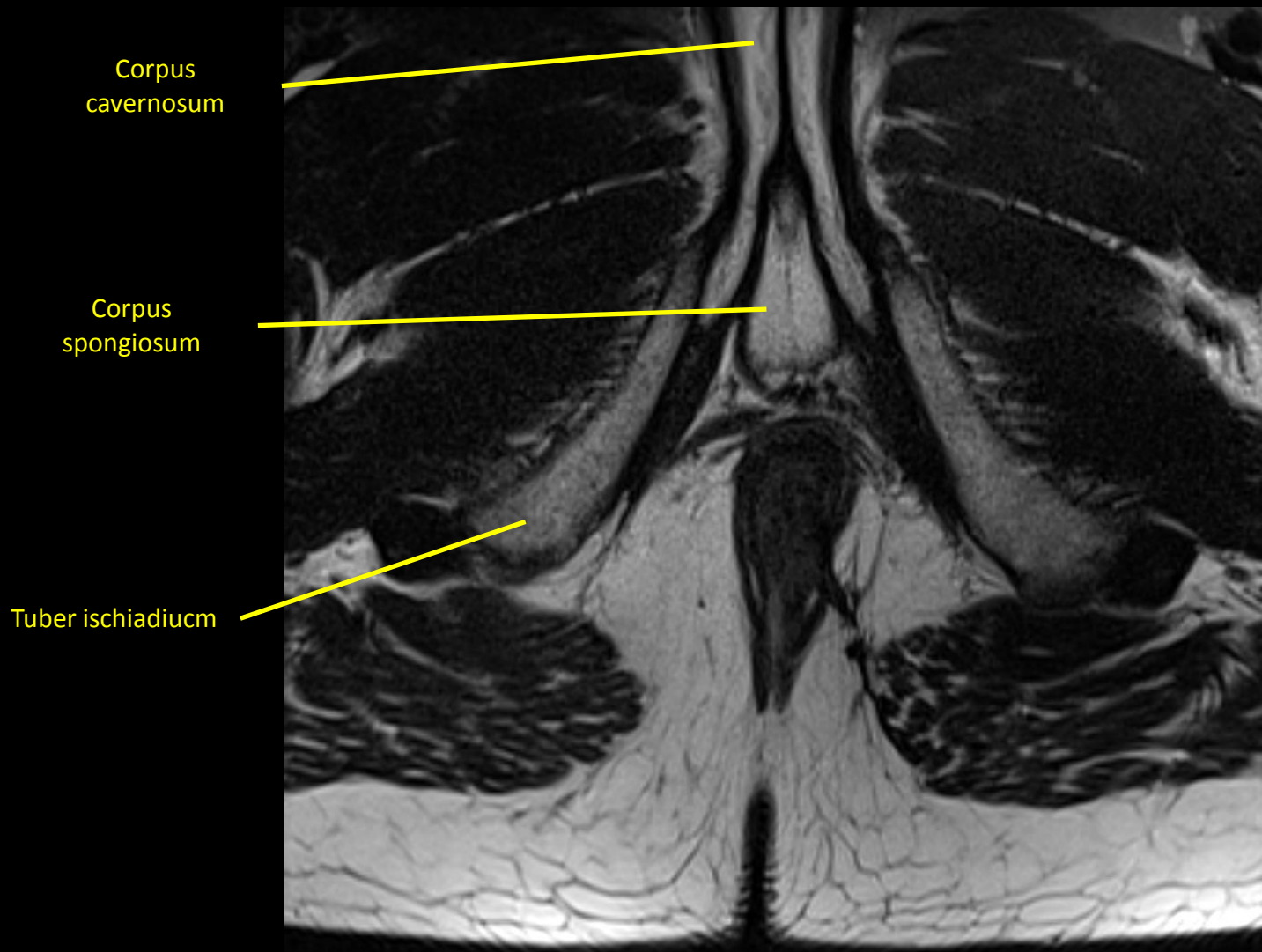

T2 - Transversal